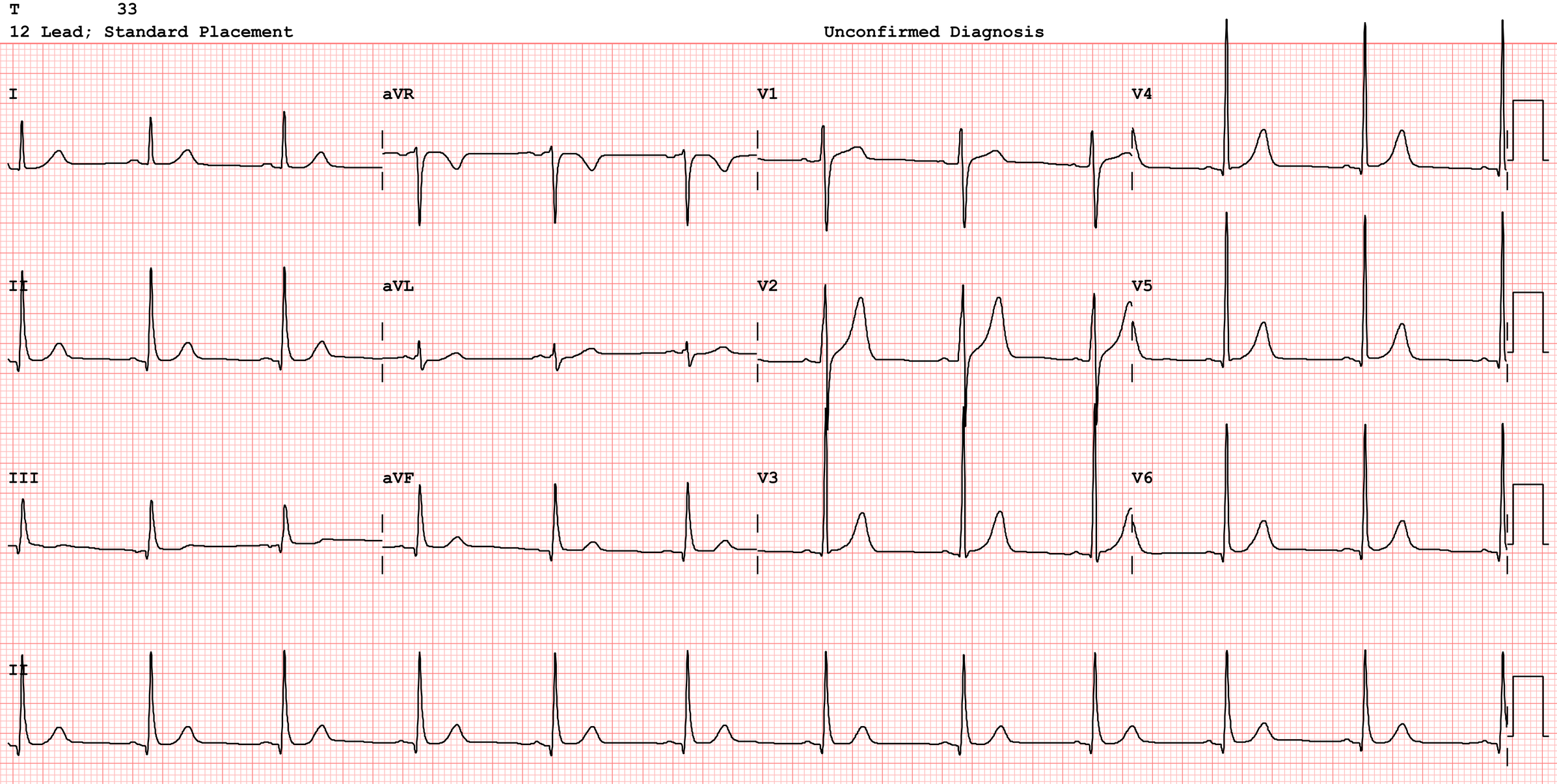
VADDEPALLY MADHUBABU 28/02/2021 12:20:04

43 Years Male SRINIVASA HEART CENTRE,HNK,WGL.

Rate	66	. SINUS RHYTHM	normal P axis, V-rate 50- 99
RR	909	. ABNORMAL R-WAVE PROGRESSION, EARLY TRANSITION	QRS area>0 in V2
PR	130	. CONSIDER LEFT VENTRICULAR HYPERTROPHY	(S V1/V2+R V5/V6) >3.50mV
QRSD	92		
QT	374		
QTcB	392		
QTcF	386		
--AXIS--			
P	10		
QRS	60		
T	33		

- ABNORMAL ECG -

12 Lead; Standard Placement Unconfirmed Diagnosis



Device: Speed: 25 mm/sec Limb: 10 mm/mV Chest: 10.0 mm/mV F 60~ 0.15-150 Hz 100B CL P?